

Image Database: Brucellosis

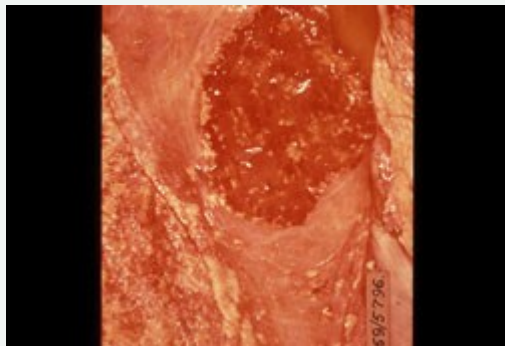

Photo #: [BRU_001](#)

Description:

Bovine, placenta. Numerous pale clumps of exudate are scattered over the cotyledon and adjacent chorion.

Credit: AFIP

[View Larger Picture](#)

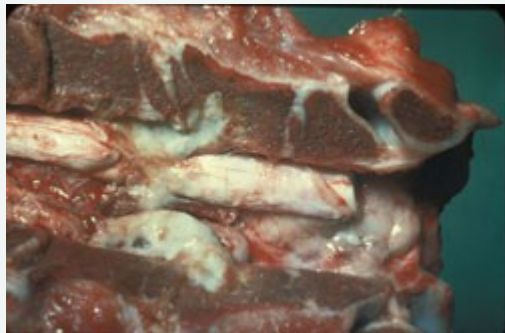

Photo #: [BRU_002](#)

Description:

Bovine, vertebrae. Purulent exudate within a vertebra extends into the adjacent spinal canal.

Credit: AFIP

[View Larger Image](#)



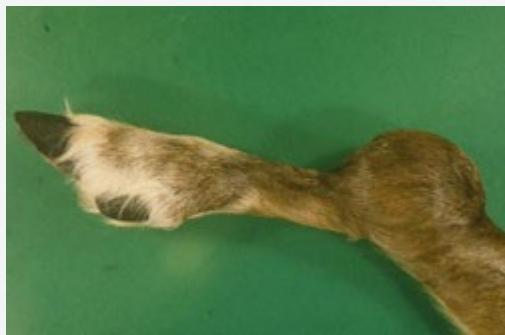

Photo #: [BRU_003](#)

Description:

Caribou, carpus, *B. suis* biovar 4. The carpal bursa is markedly swollen and fluctuant.

Credit: Dr. G. Wobeser, Canadian Cooperative Wildlife Health Centre

[View Larger Image](#)



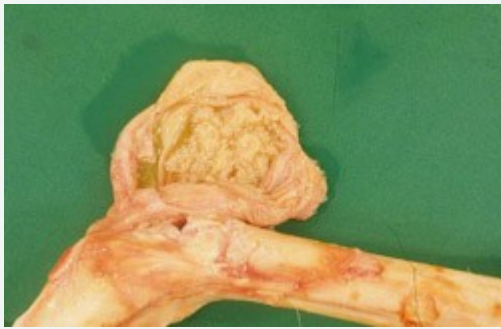

[View Larger Image](#)

Photo #: [BRU_004](#)

Description:

Caribou, carpus, *B. suis* biovar 4. The carpal bursa contains purulent exudate.

Credit: Dr. G. Wobeser, Canadian Cooperative Wildlife Health Centre



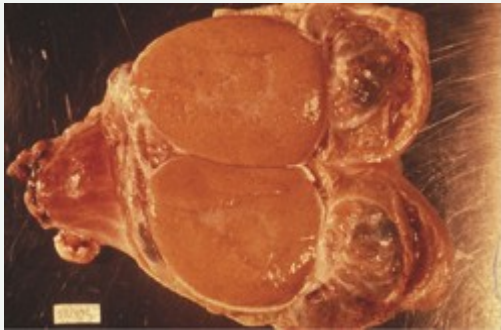

[View Larger Image](#)

Photo #: [BRU_005](#)

Description:

Sheep, testis (bisected). The epididymis is markedly enlarged and contains bands of fibrous tissue (chronic epididymitis). In this case, the testis itself is relatively unaffected.

Credit: AFIP

